PROCEDURE IMAGES:

	
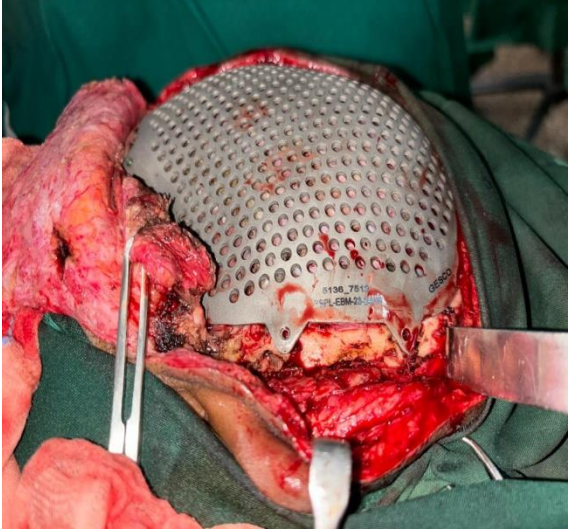

LEFT FTP DECOMPRESSIVE CRANIECTOMY DEFECT	INTRA OP TITANIUM MESH
	
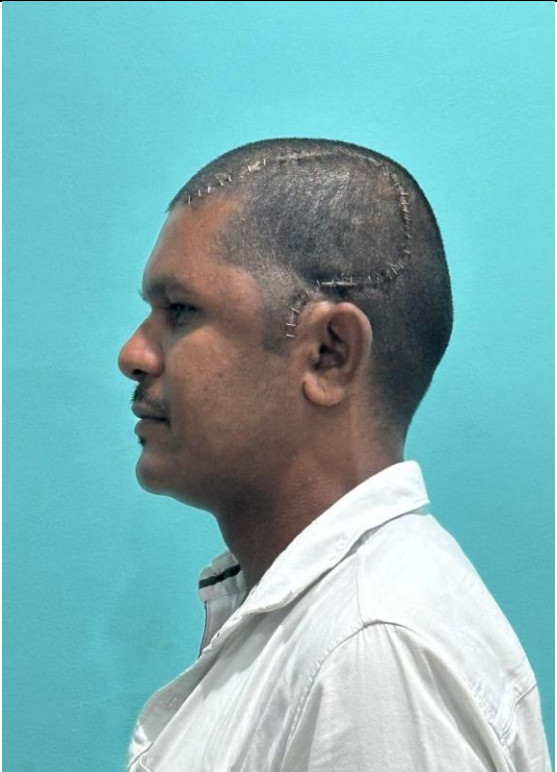

POST OP	POST OP



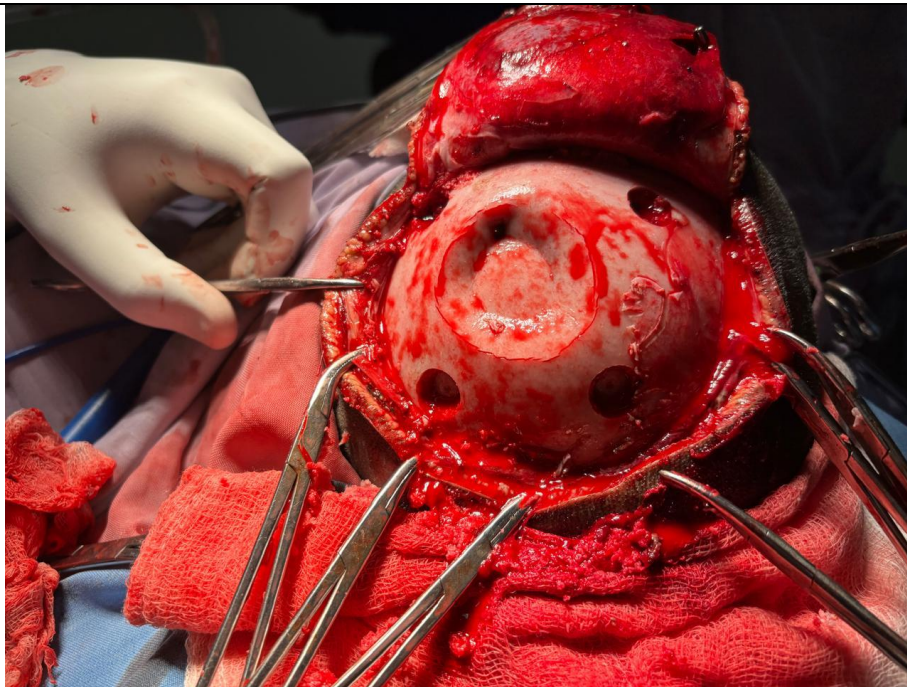

CHILDREN DEPRESSED FRACTURE SKULL



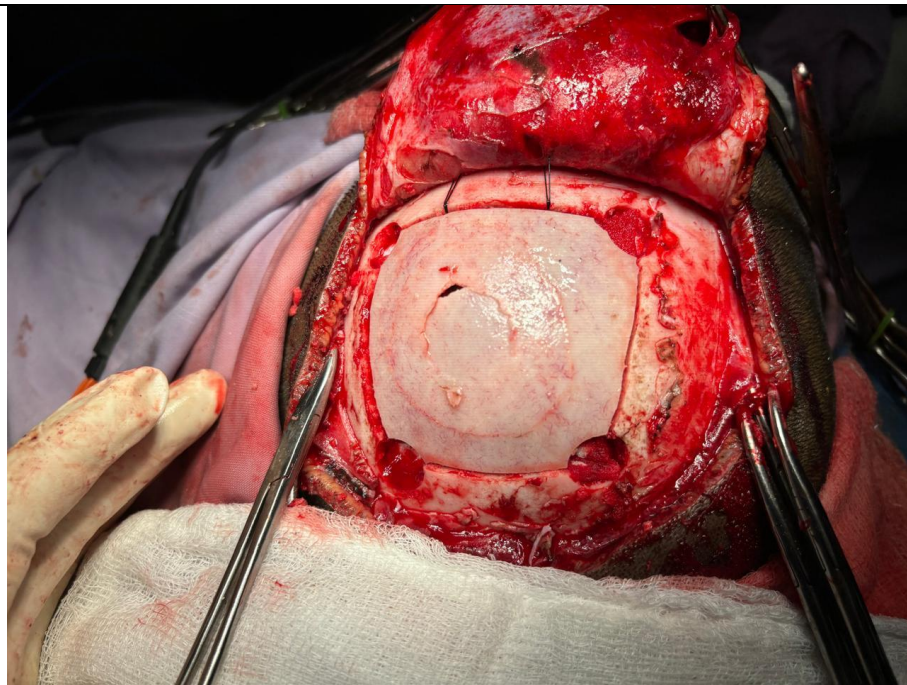

INTRA OP



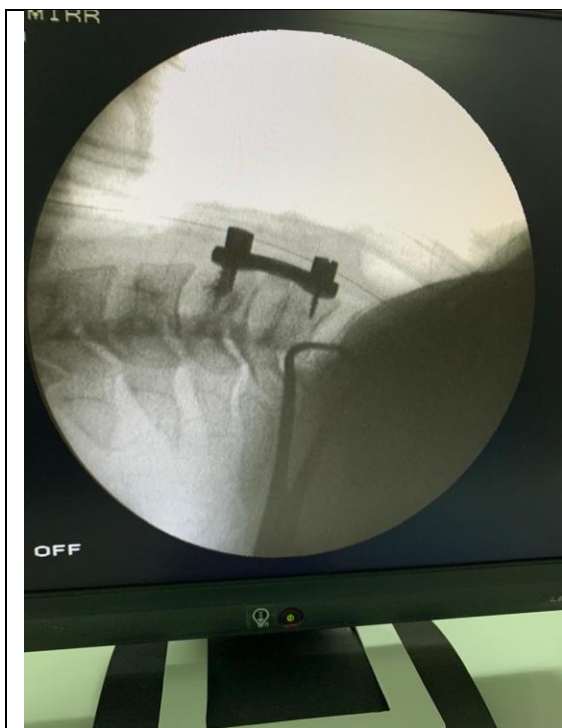

ACDF (1)



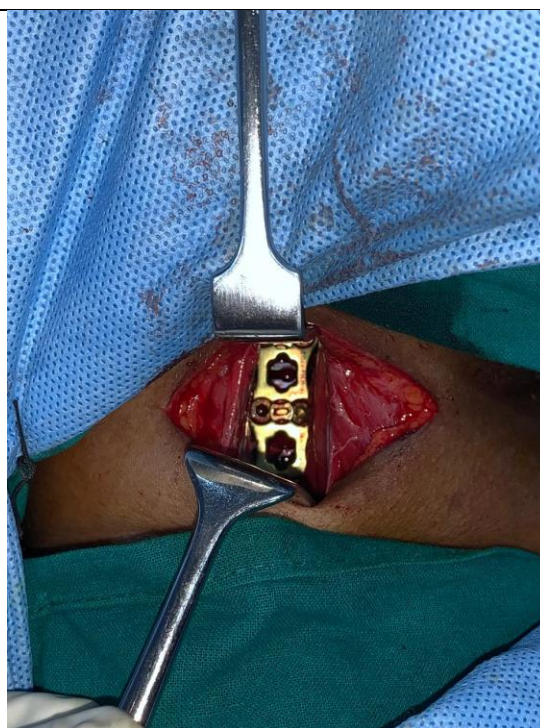

ACDF (2)



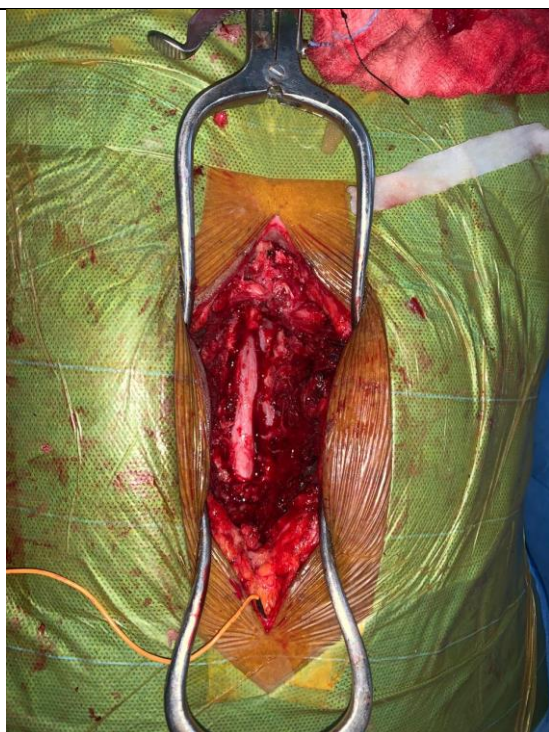

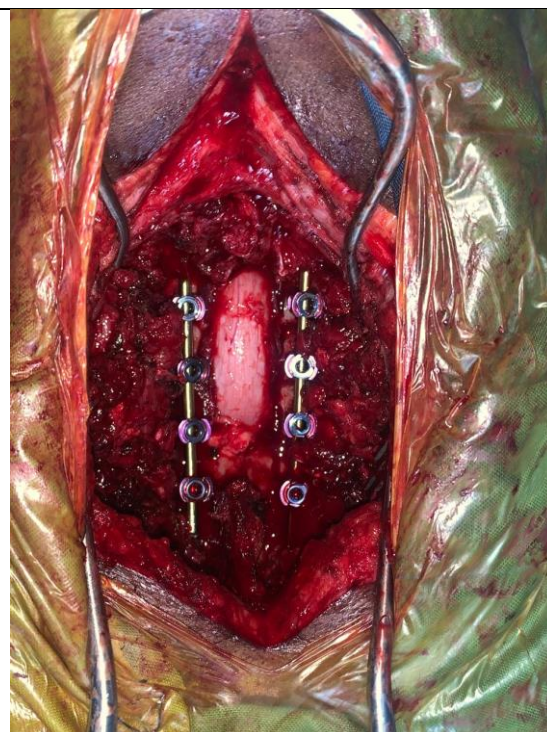

**POSTERIOR STABILISATION
(LATERAL MASS SCREWS)**



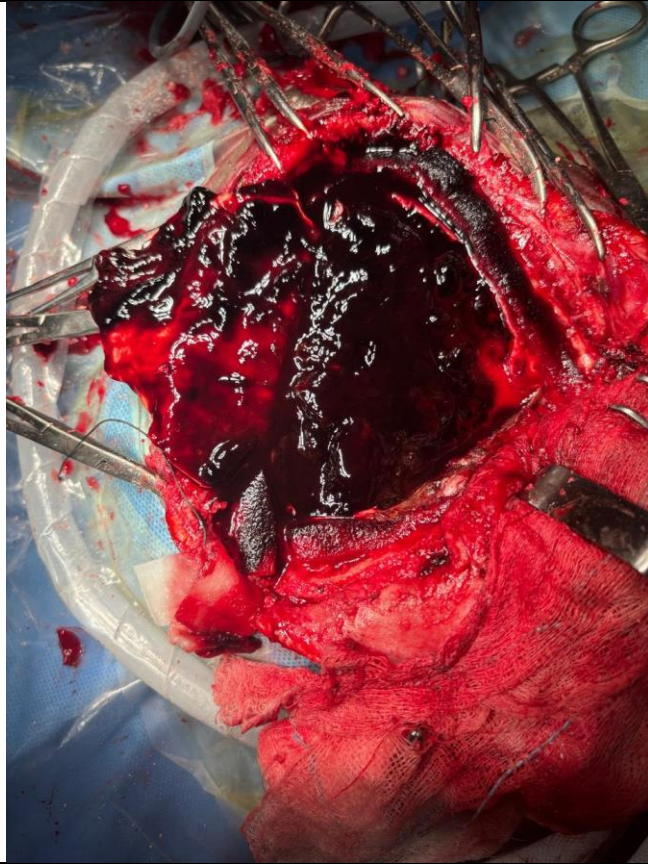

SDH INTRA OP



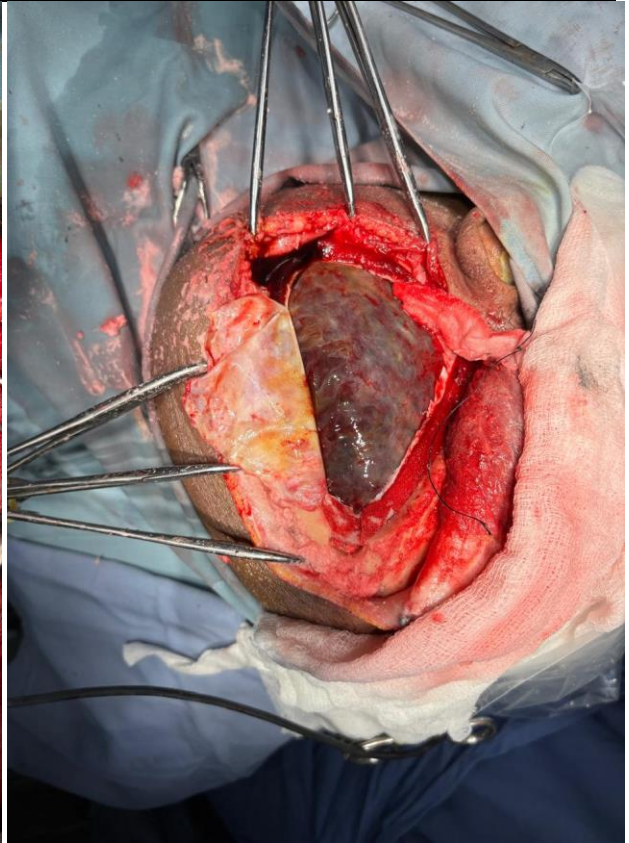

SUBACUTE SDH WITH MEMBRANE



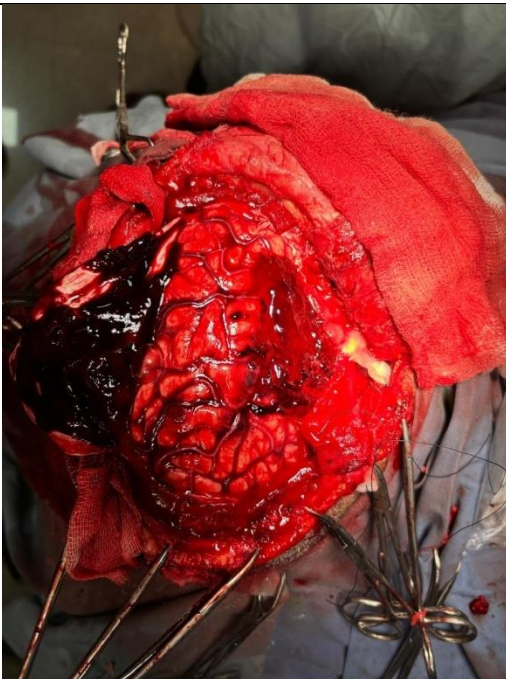

INTRAOP SDH EVACUATION



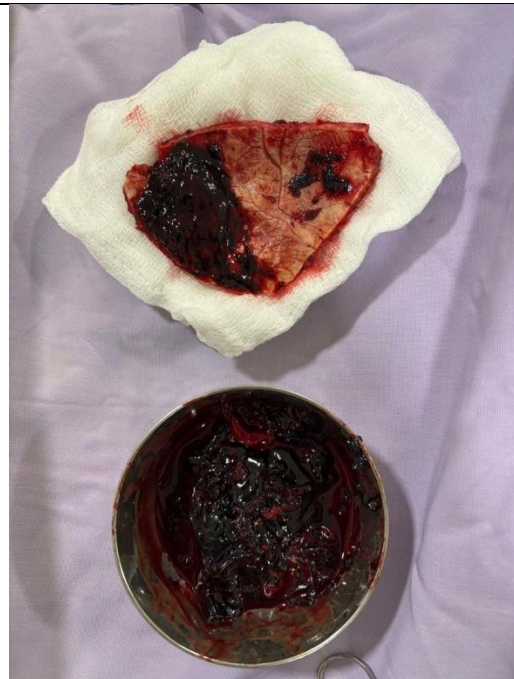

EDH



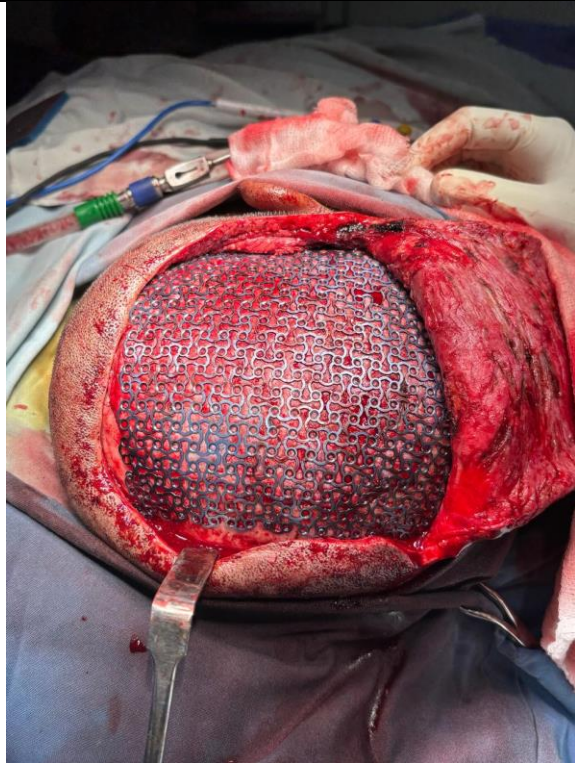

TITANIUM MESHPLASTY



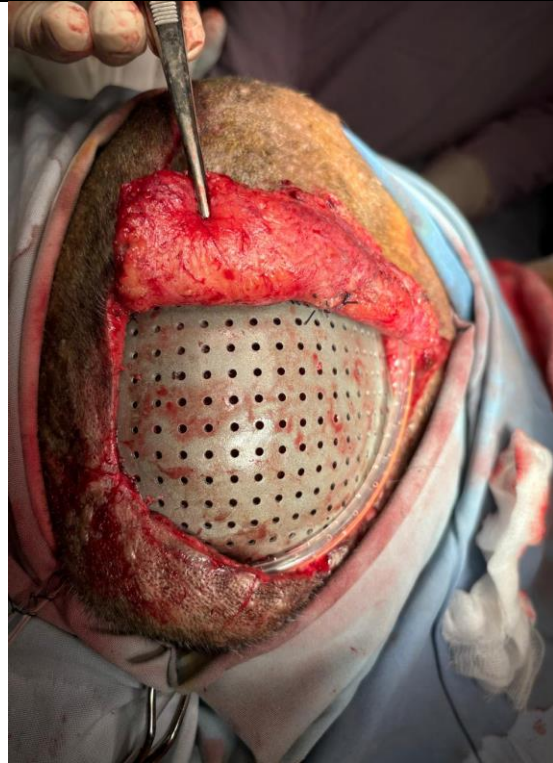

TITANIUM MESHPLASTY



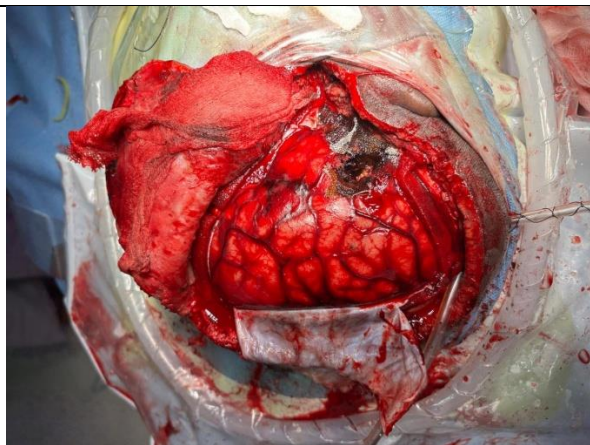

TBI – CONTUSECTOMY



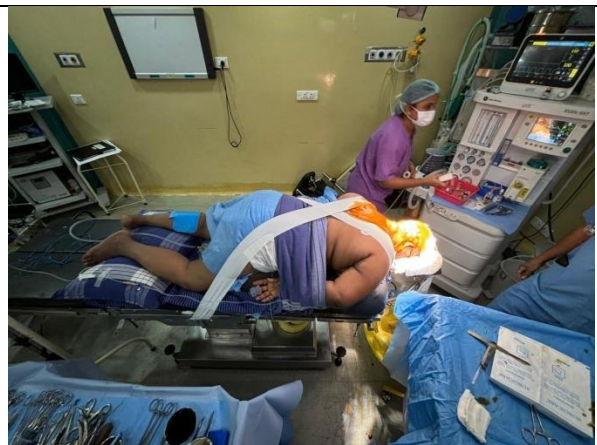

PATIENT POSITIONING